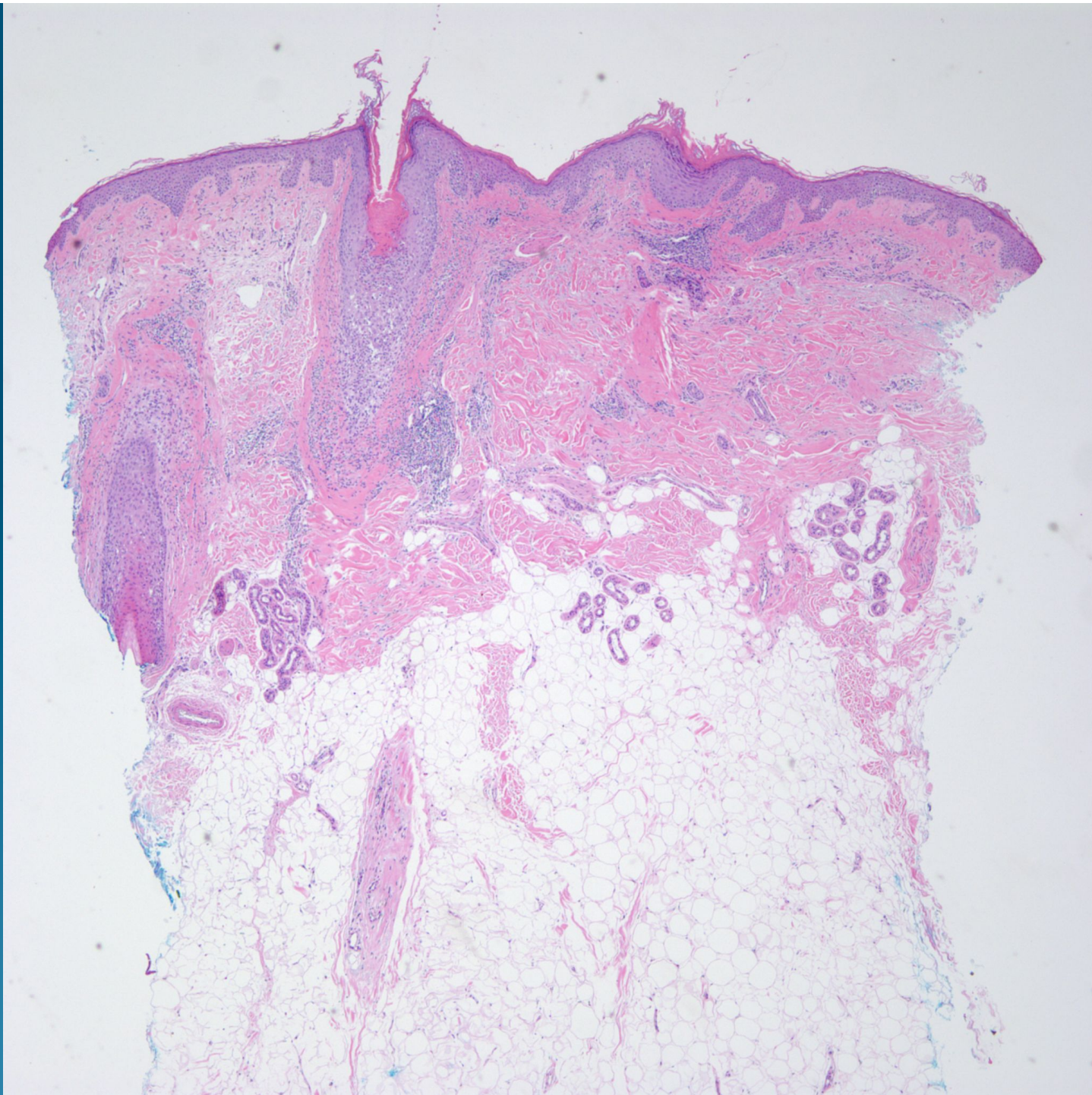
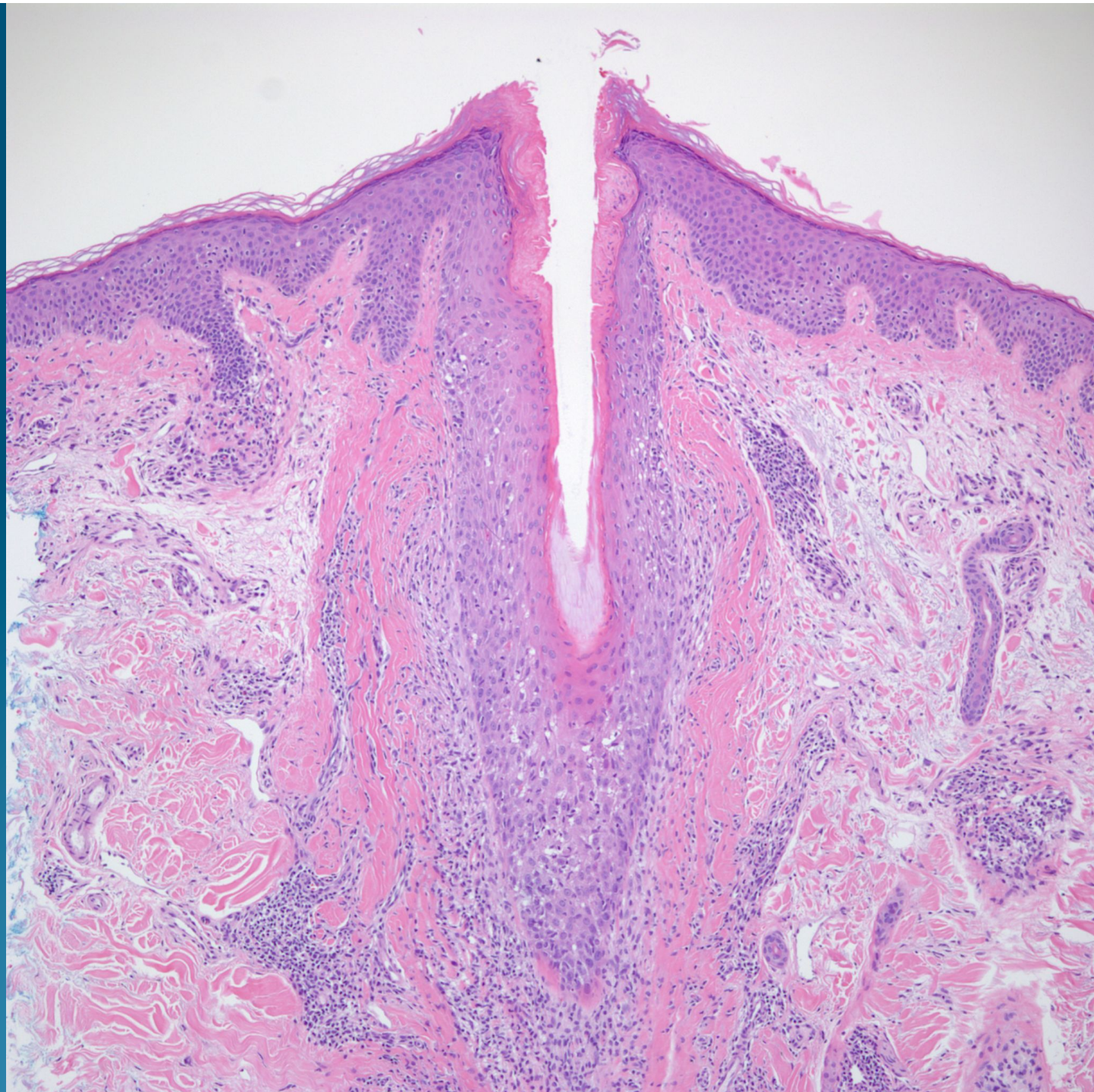
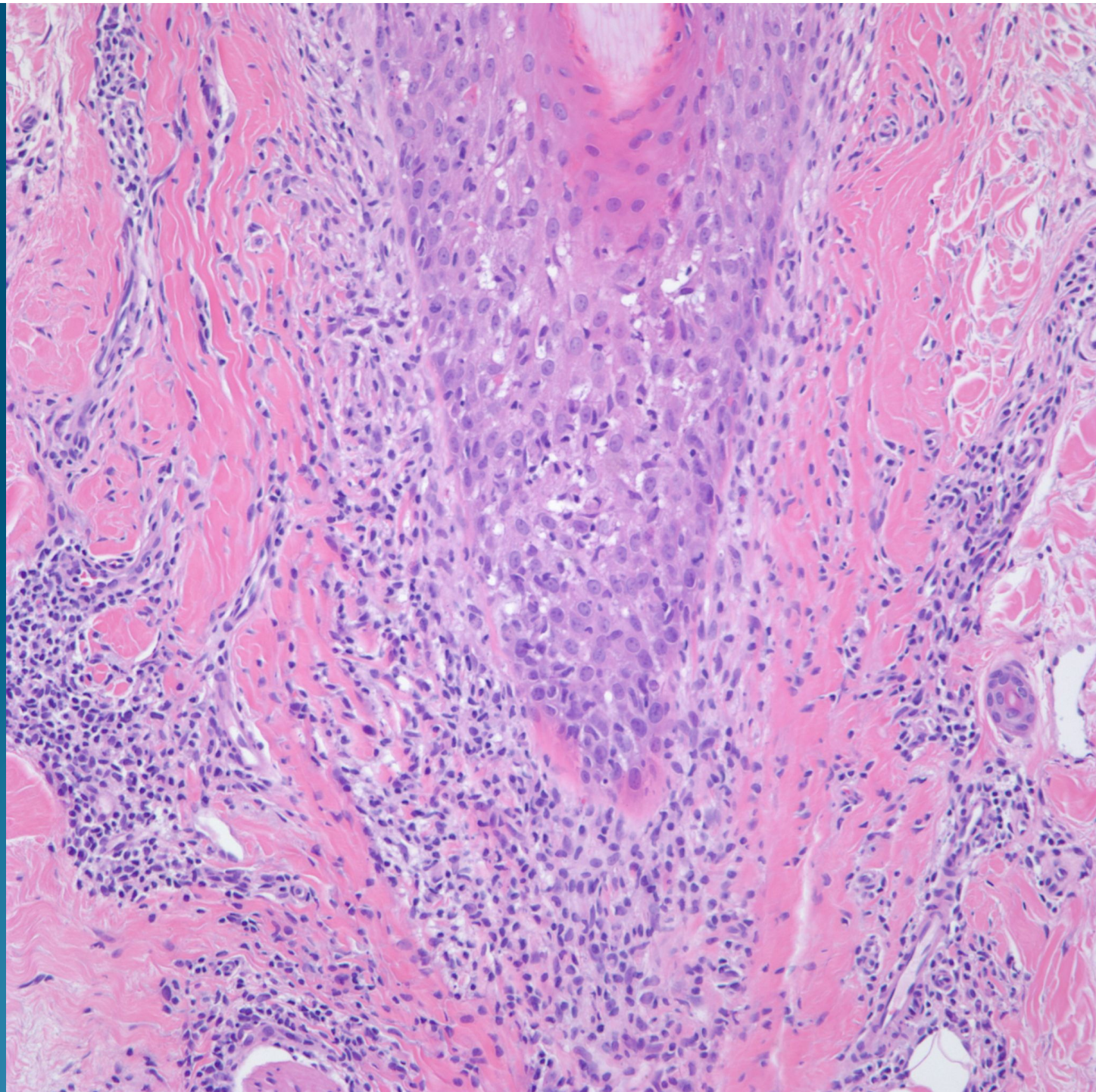
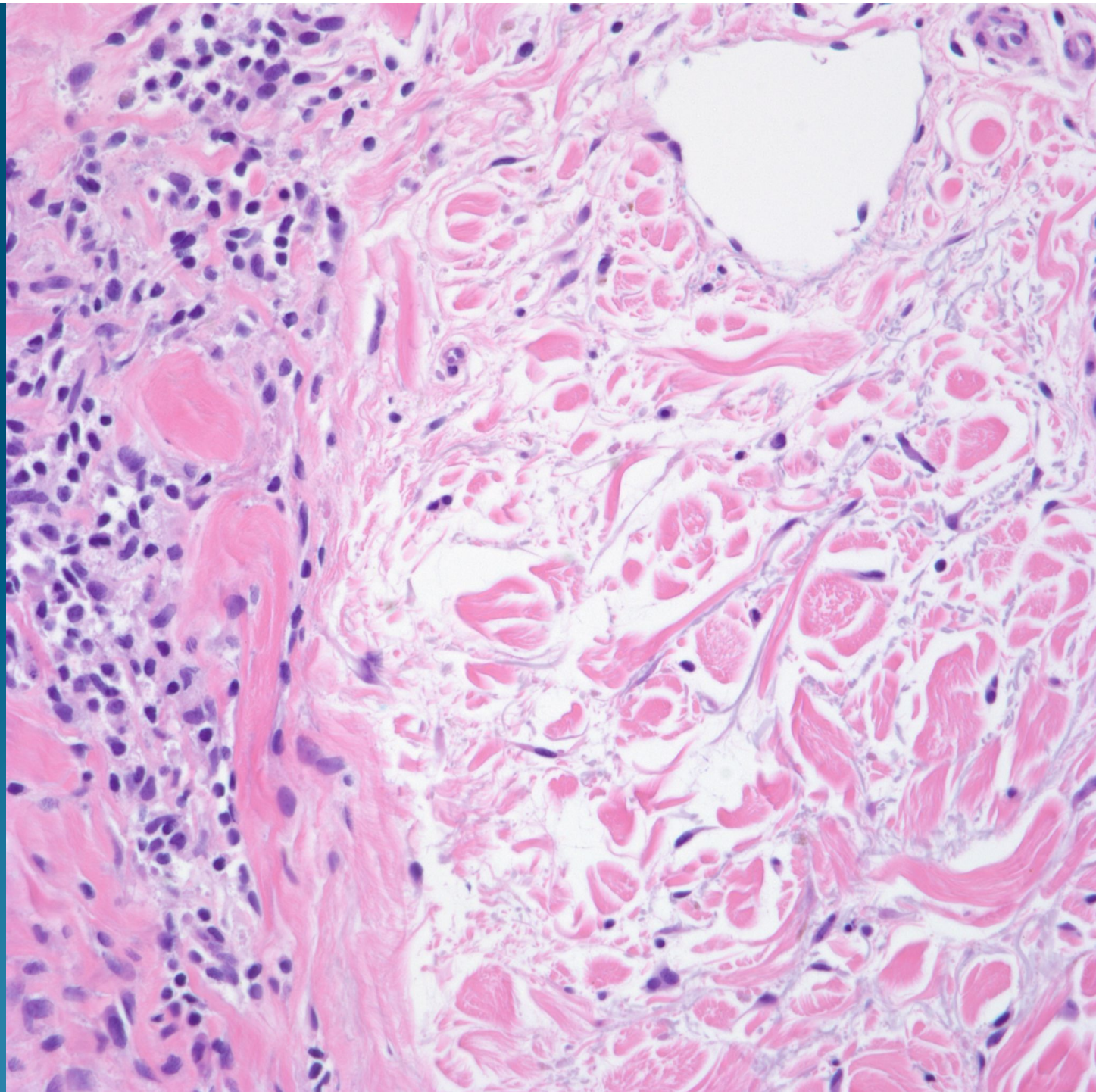










Discoid Lupus Erythematosus with Scarring Alopecia

Follicular
plugging

Dermal
mucin

Interface
dermatitis

Superficial
And deep
Perivascular
And
Periadnexal
Lymphocytic
infiltrate

